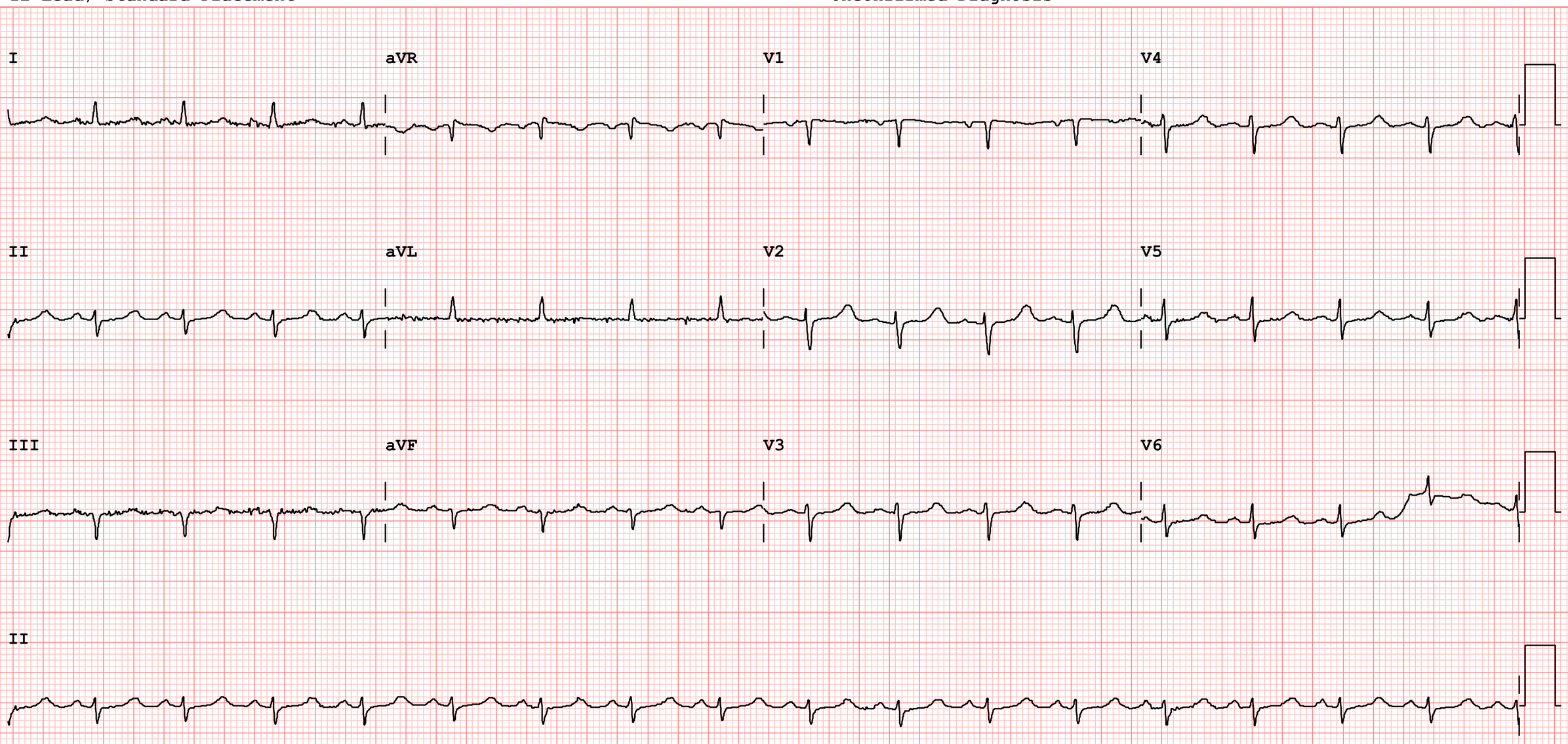
KODATI MOULIKA 09/07/2021 18:10:38

28 Years Female SRINIVASA HEART CENTRE,HNK,WGL.

Rate	102	. SINUS TACHYCARDIA.....rate> 99
RR	588	. LEFT AXIS DEVIATION.....QRS axis (-30,-90)
PR	154	. LOW VOLTAGE, EXTREMITY AND PRECORDIAL LEADS.....extremity<0.5mV, precordial<1.0mV
QRSD	80	. BORDERLINE PROLONGED QT INTERVAL.....QTc >475mS
QT	367	
QTcB	479	
QTcF	438	
--AXIS--		
P	62	
QRS	-42	
T	55	

- ABNORMAL ECG -

12 Lead; Standard Placement Unconfirmed Diagnosis



Device: Speed: 25 mm/sec Limb: 10 mm/mV Chest: 10.0 mm/mV F 60~ 0.15-150 Hz 100B CL P?